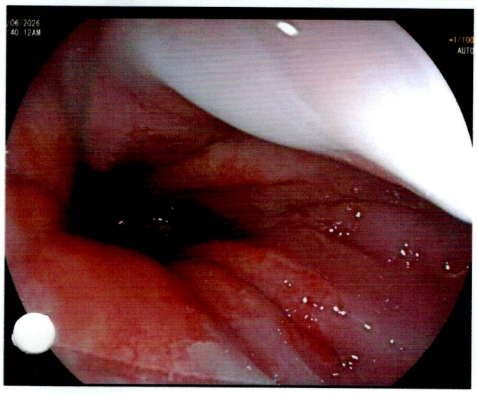
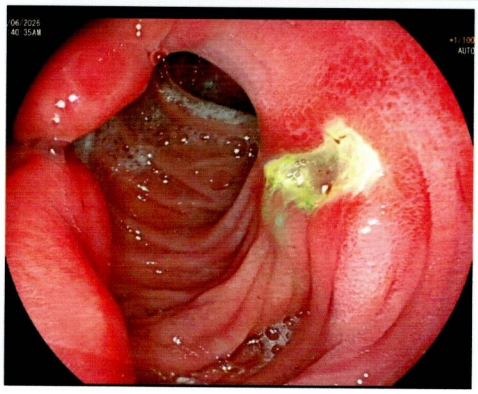
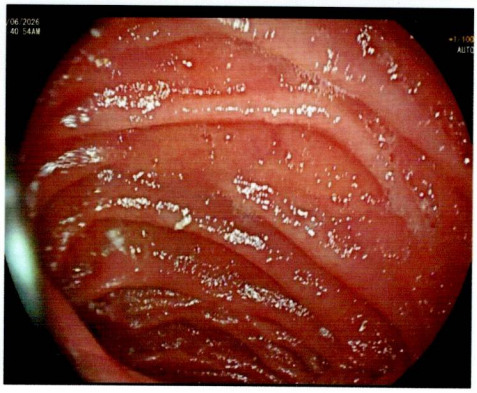
Apollo Imperial HOSPITALS

Zakir Hossain Road, Pahartali, Chattogram - 4202

Identity No.	IHL1037895	**Visit Date**	07 June, 2026
Patient Name	M MOHSIN CHOWDHURY	**Age / Sex**	58 / Male
History	N/A	**Instrument**	FUJIFLIM EP 6000
Referrer	N/A	**Bed**	OPD

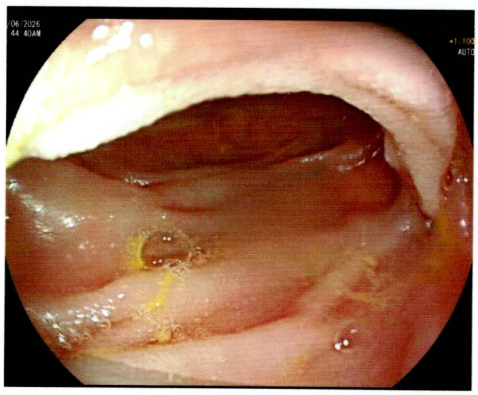
ENDOSCOPIC PROCEDURE REPORT

Procedure : UPPER GI ENDOSCOPY

Indication : N/A

Medication : INJ - POPOFOL + MIDAZOLAM



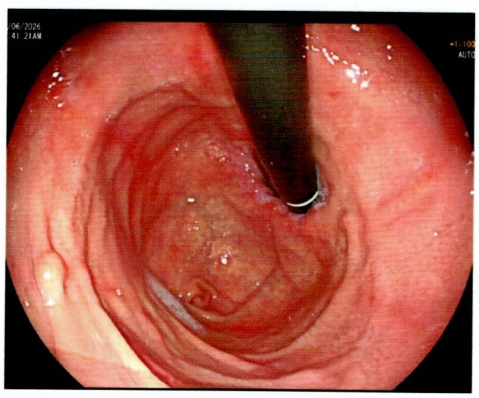
FINDINGS:
Post gastrojejunostomy bypass status

- ***Esophagus:-***

The esophageal lumen, peristalsis, and vasculatures appear normal. The upper and the lower esophageal sphinters are normal in position. LES appear lax

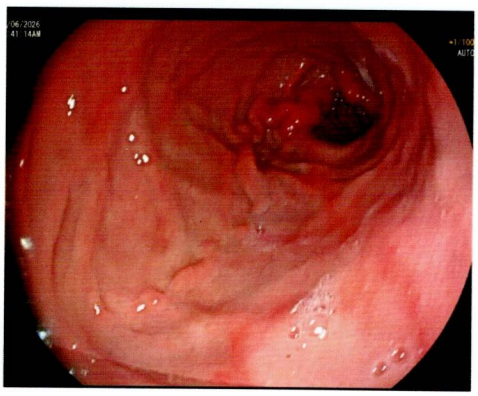
- ***Stomach:-***

Bipass stoma shows chronic white base ulcer. Gastric mucosa appear inflamed, shows erythema & erosions noted all through.
Afferent and efferent loops are seen structurally intact.



- **Biopsy:** Taken for RUT, and for HPS (Stroma ulcer).
- **RUT for HP: Positive +++**

COMMENTS: Pangastritis with chronic ulcer at stroma margin with Post gastricbypass status.
Positive RUT for H Pylori.



Dr. A. T. M Mohiuddin Chowdhury
Consultant, Gastroenterology
Apollo- Imperial Hospitals